

The muscular and myofascial inflammation – of Fibromyalgia can be objectively and accurately documented & monitored

Difficult to diagnose TMJ syndromes can be assessed to show the combined effects of inflammation as well as neurological dysfunction

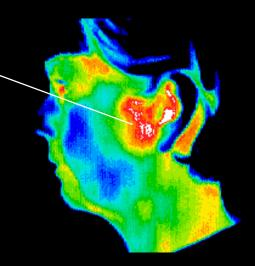

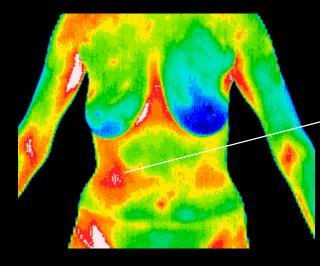

Visceral dysfunction like this diverticulitis can be localized for either further investigation or treatment Autonomic patterns are normally hypothermic and can relate to organ dysfunction like this CAD

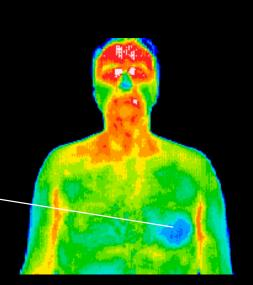

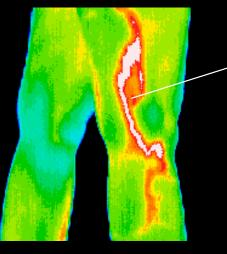

 This phlebitis was not detected by other tests.
Vascular pain and inflammation can be graphically shown with Meditherm DITI

Left brachial plexus entrapment causing weakness and pain in the lower arm

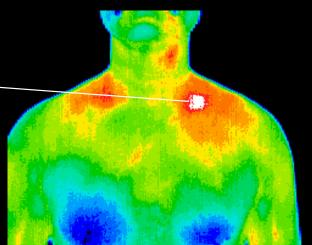

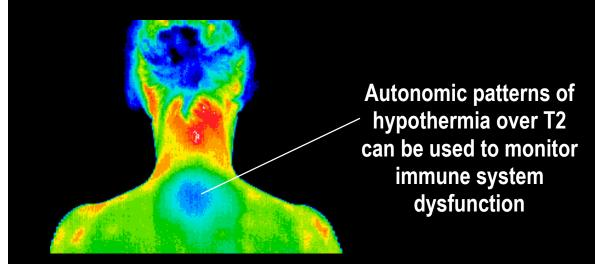

RSD / CRPS _____ and all sympathetic pain syndromes are easily detected

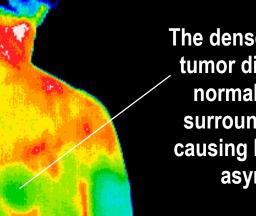

The denser tissue of a tumor displaces the normally perfuse surrounding tissue causing hypothermic asymmetry

